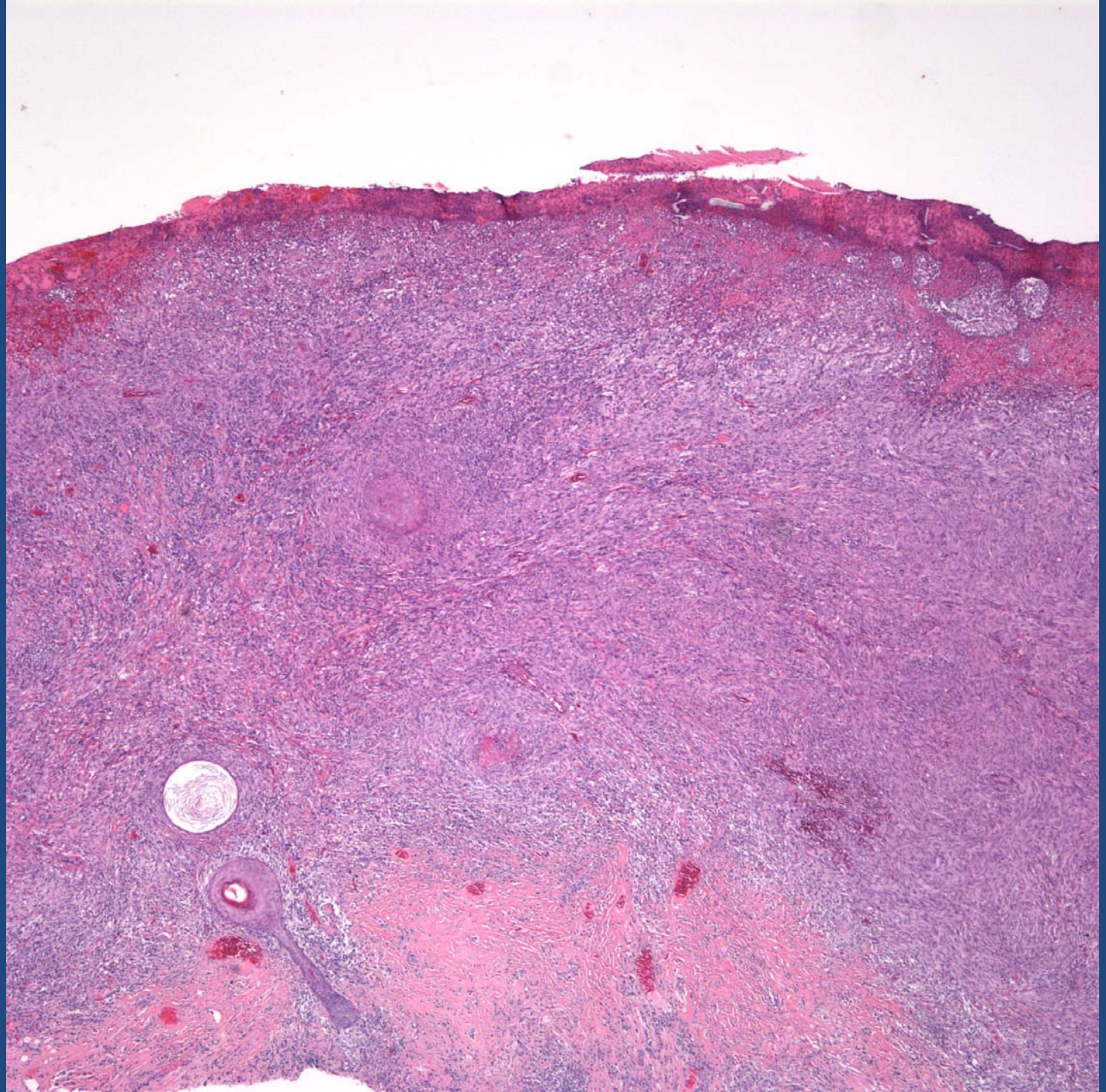

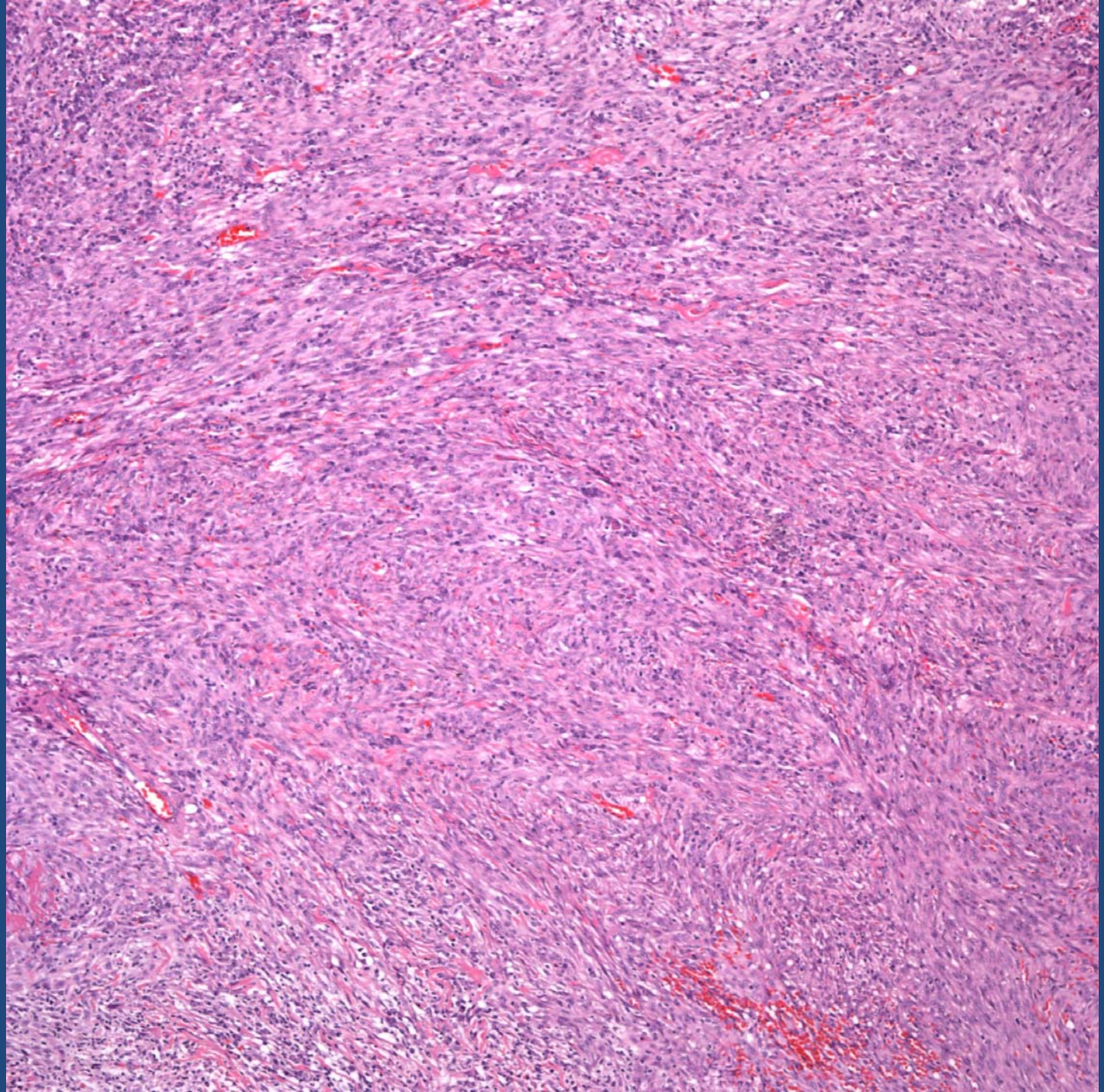

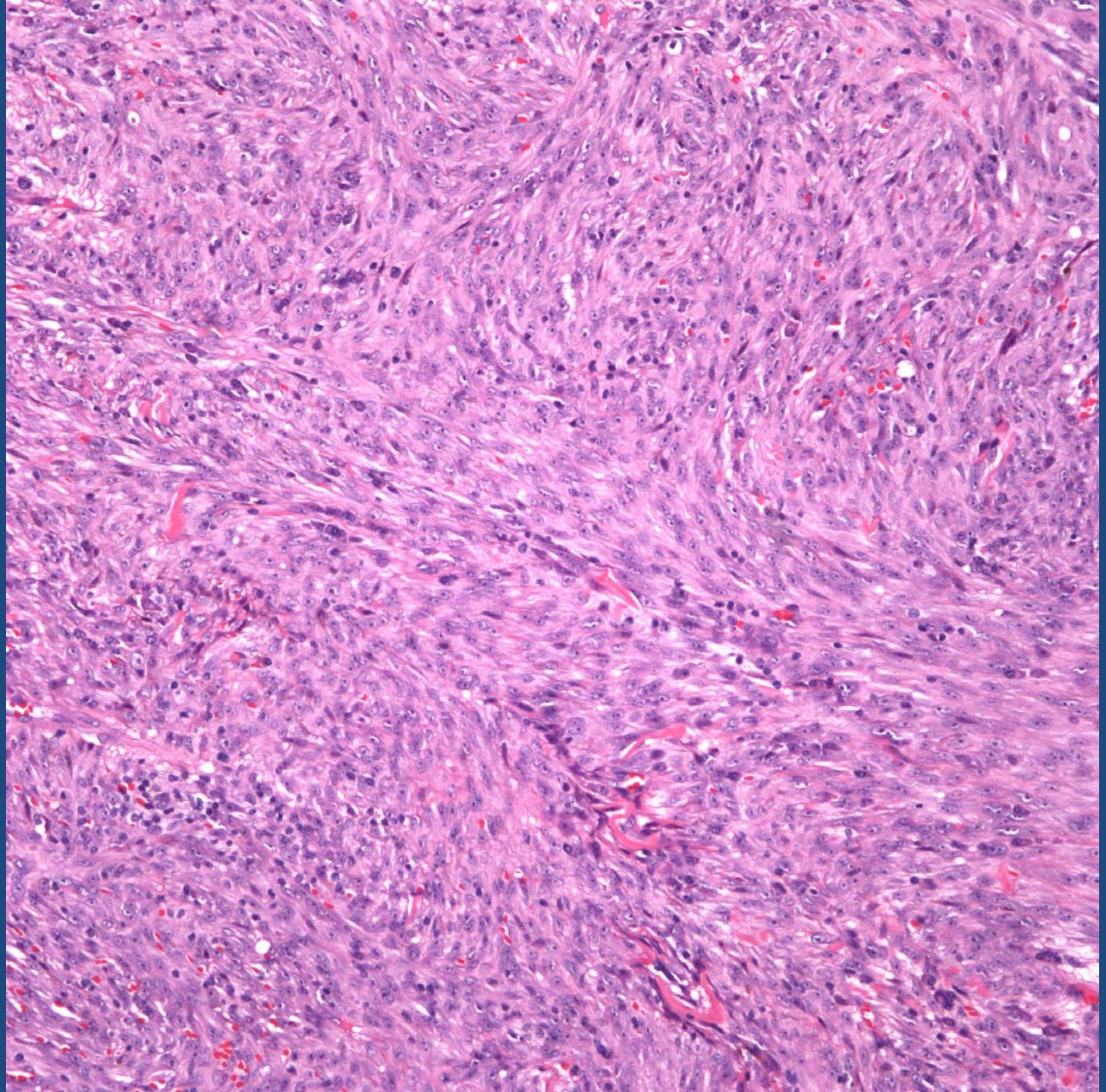

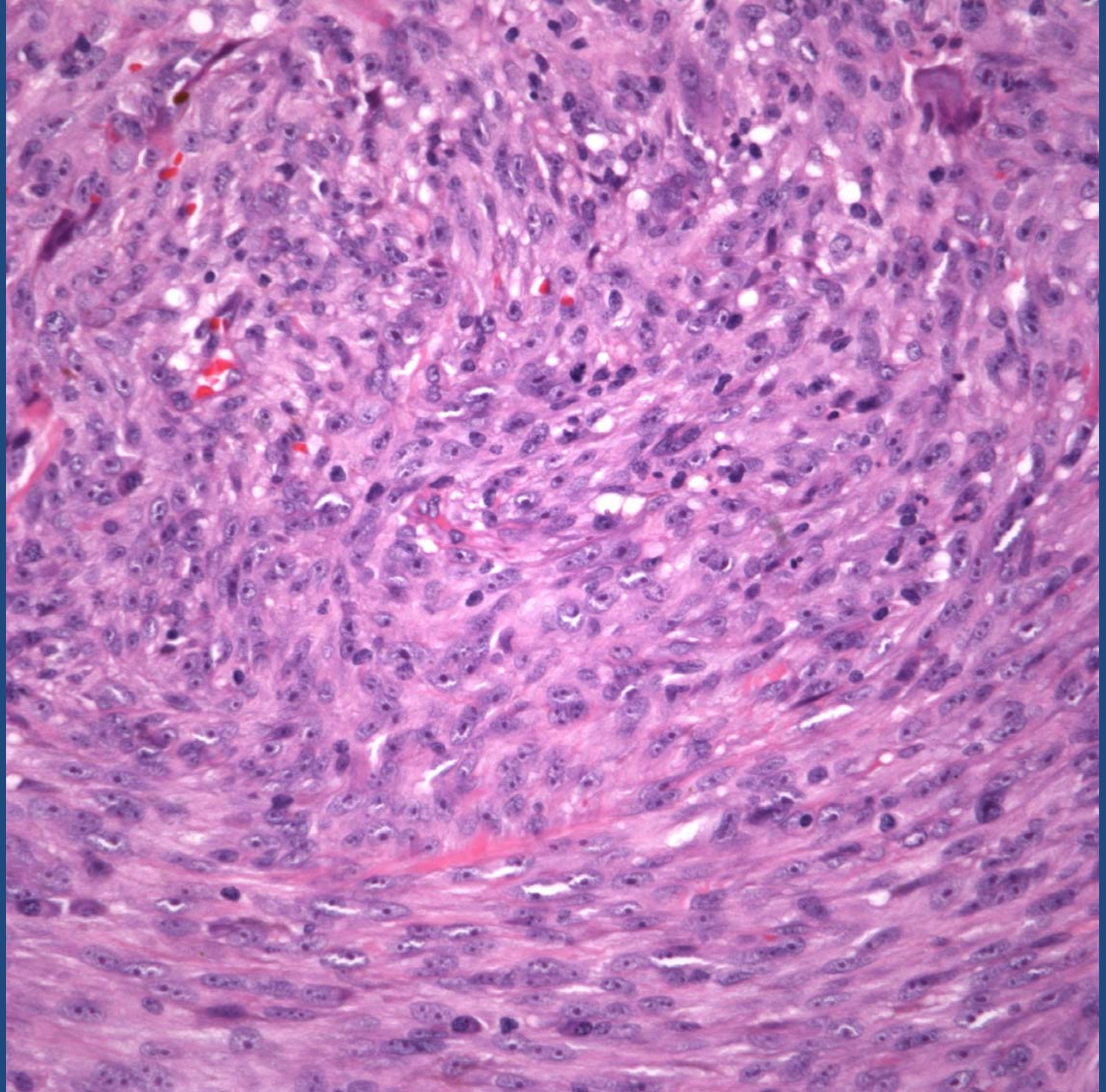

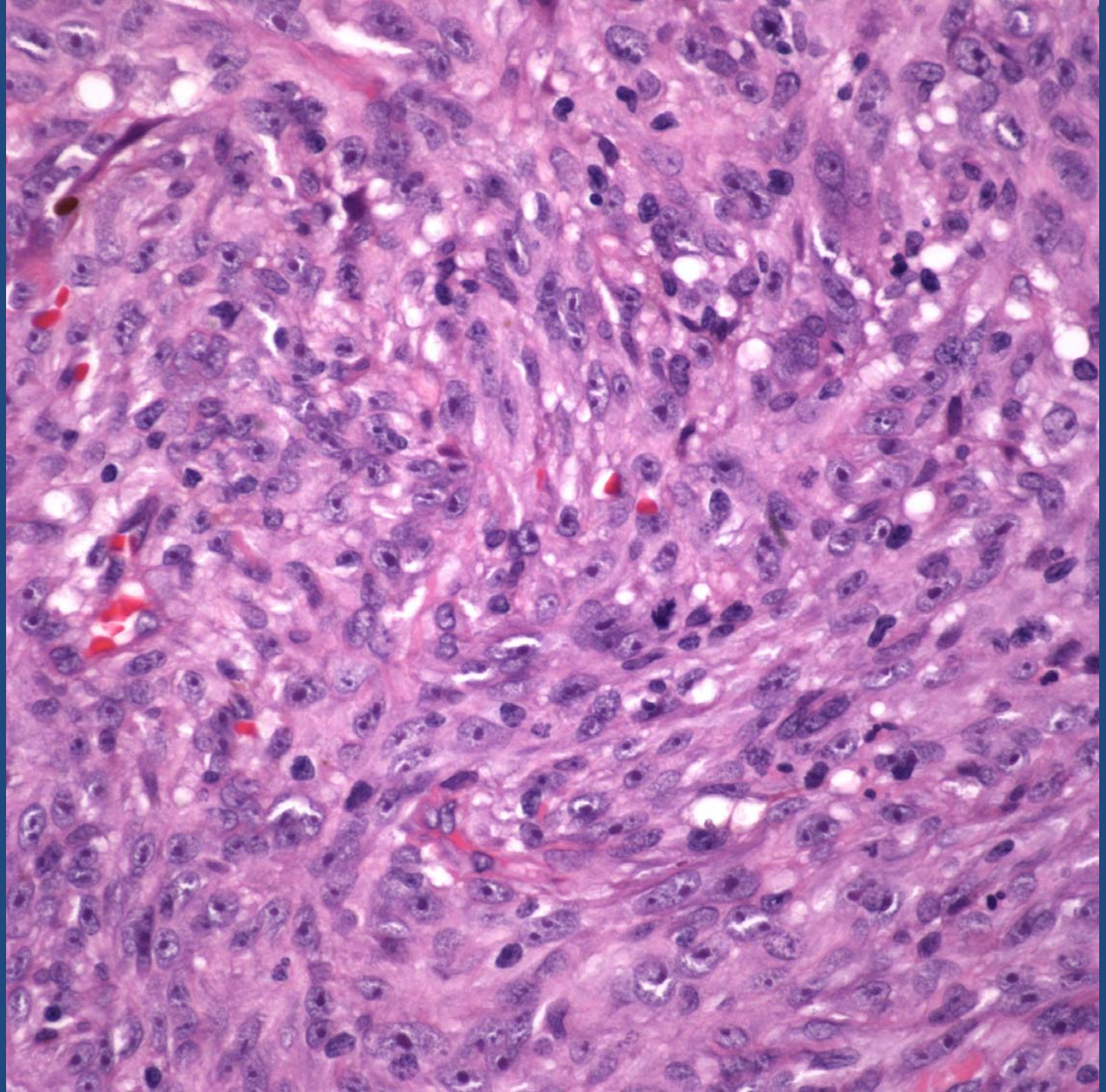

Atypical Fibroxanthoma (AFX)

Pearls

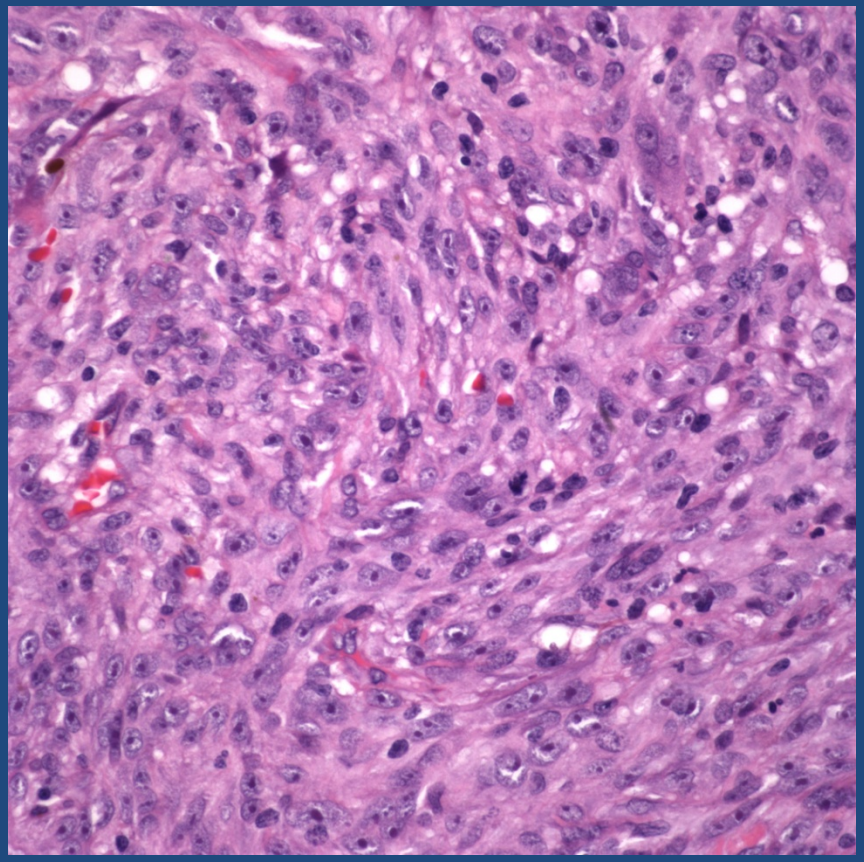

- Cytologically malignant spindle cell neoplasm
- Closely abuts overlying epidermis
- Spindle cells, polyhedral cells, and clear cells in varying combinations
- May have prominent storiform configuration