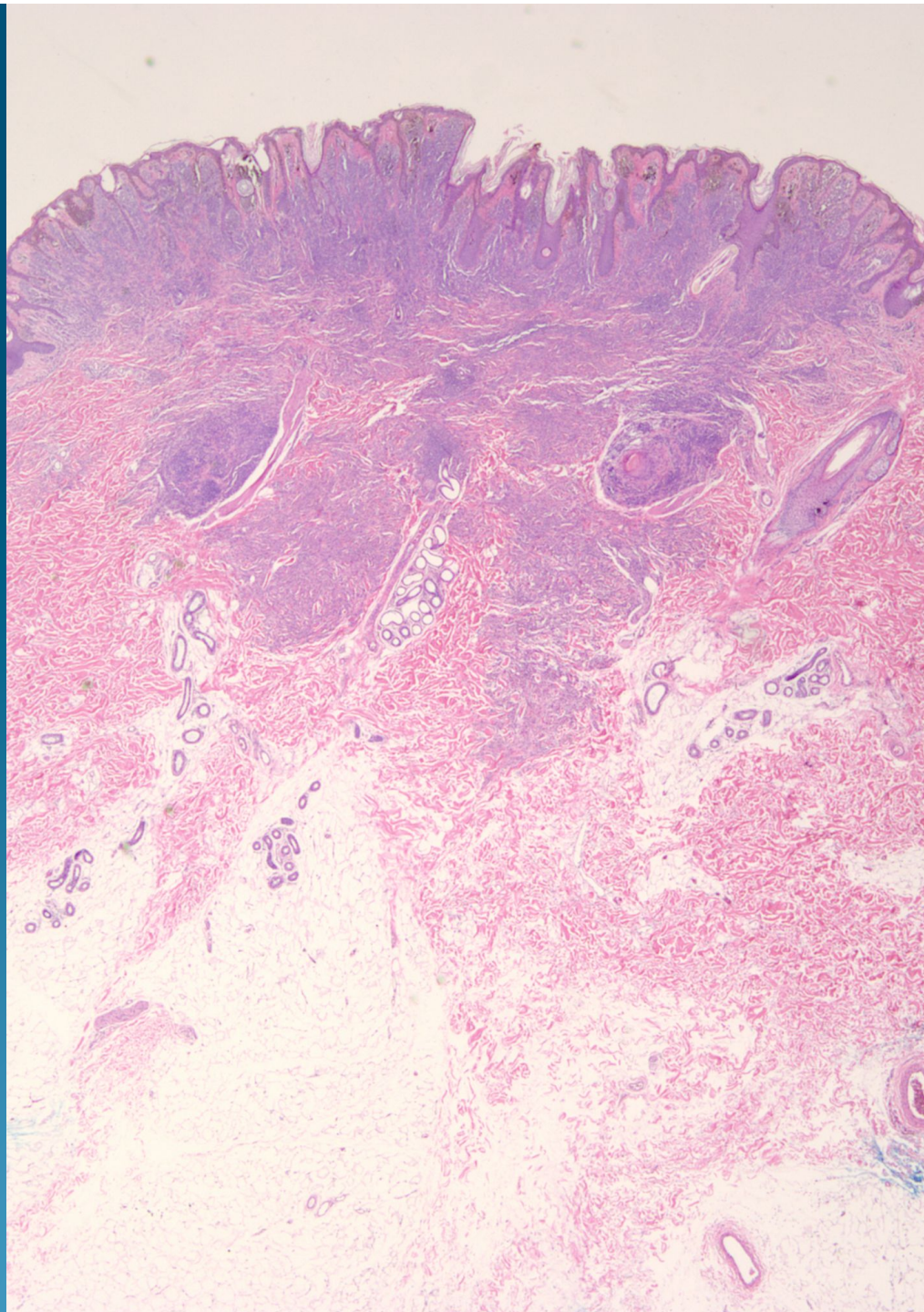
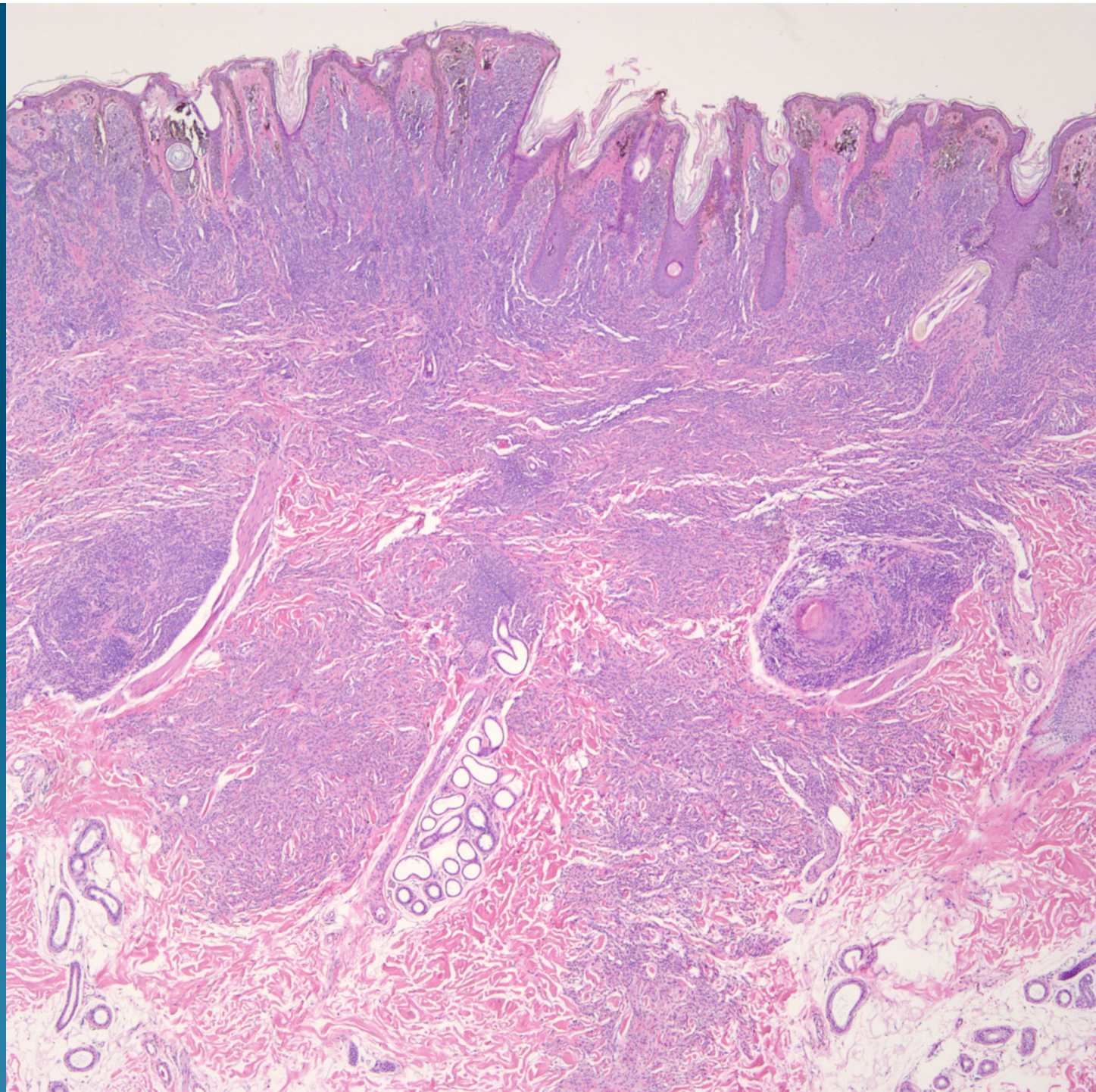
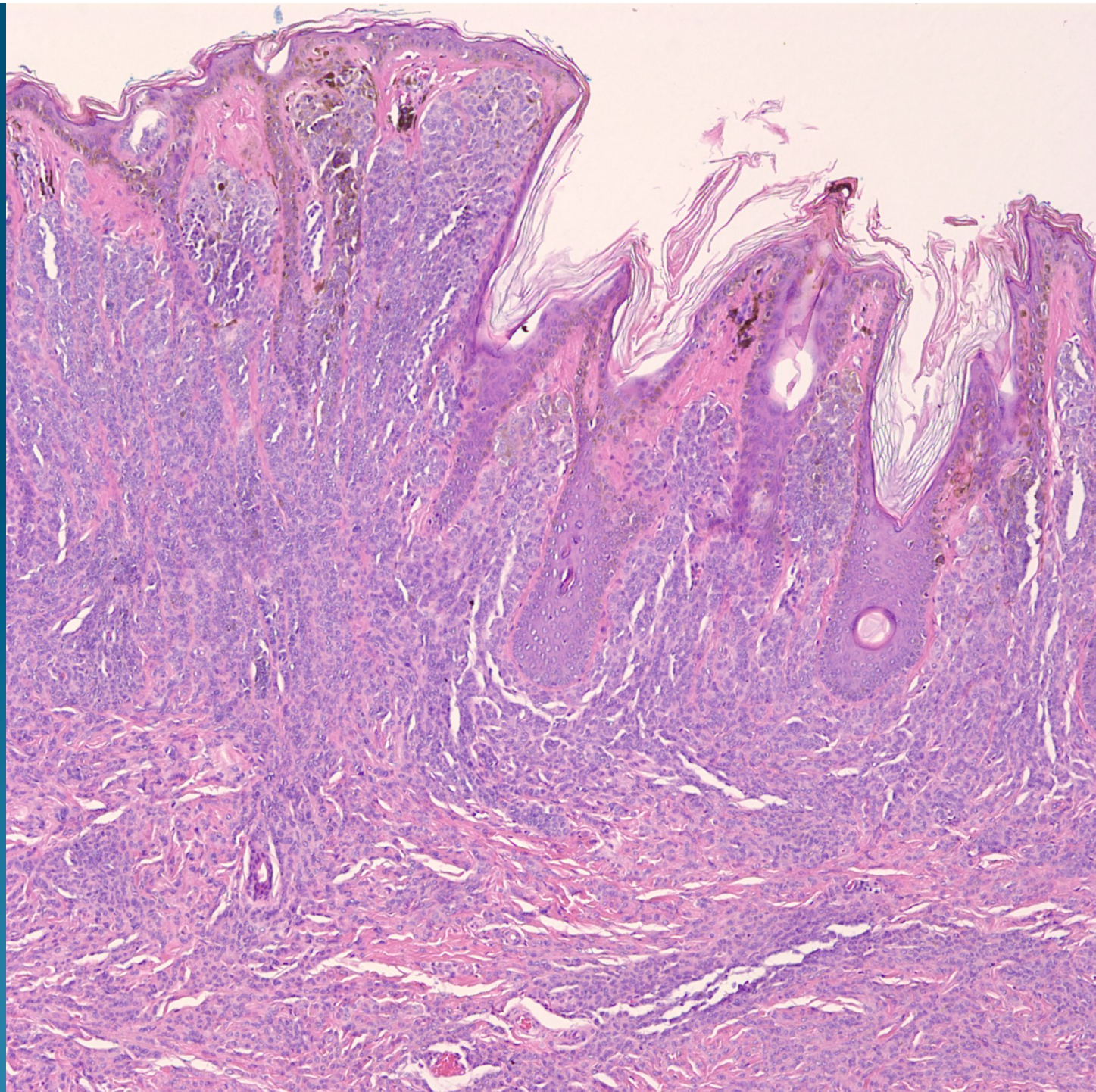
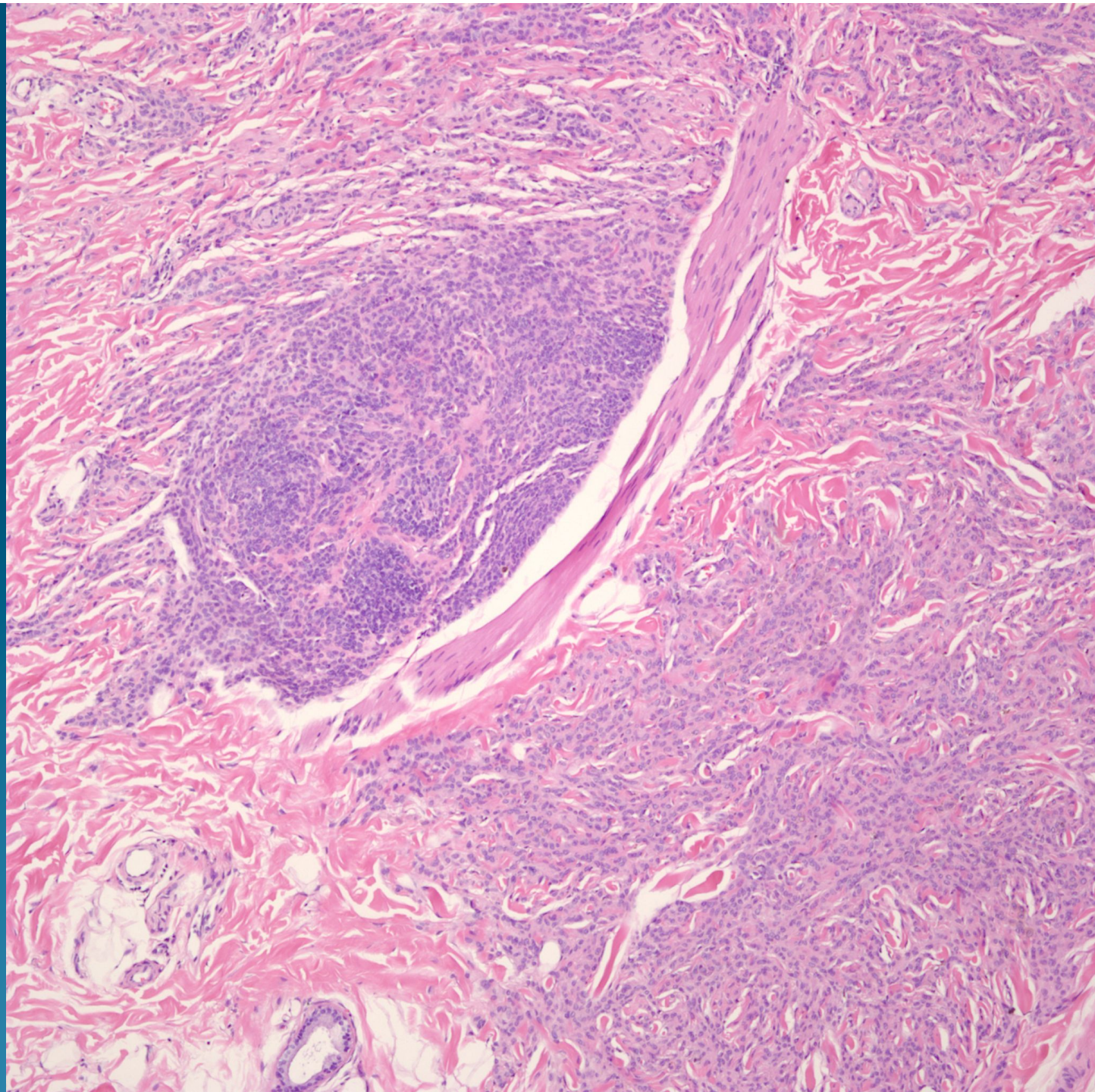
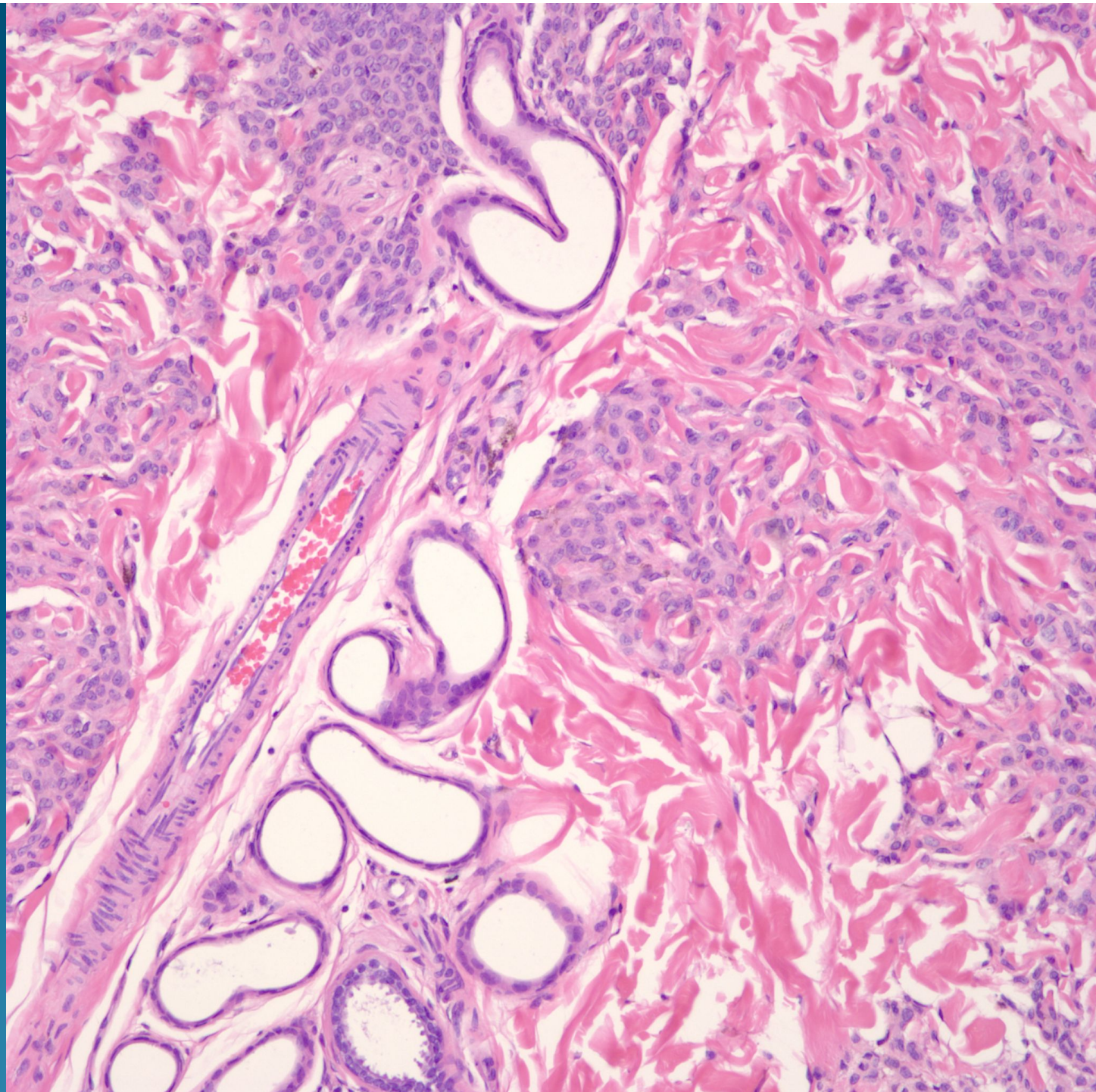






Melanocytic Nevus, Congenital Type

Pearls



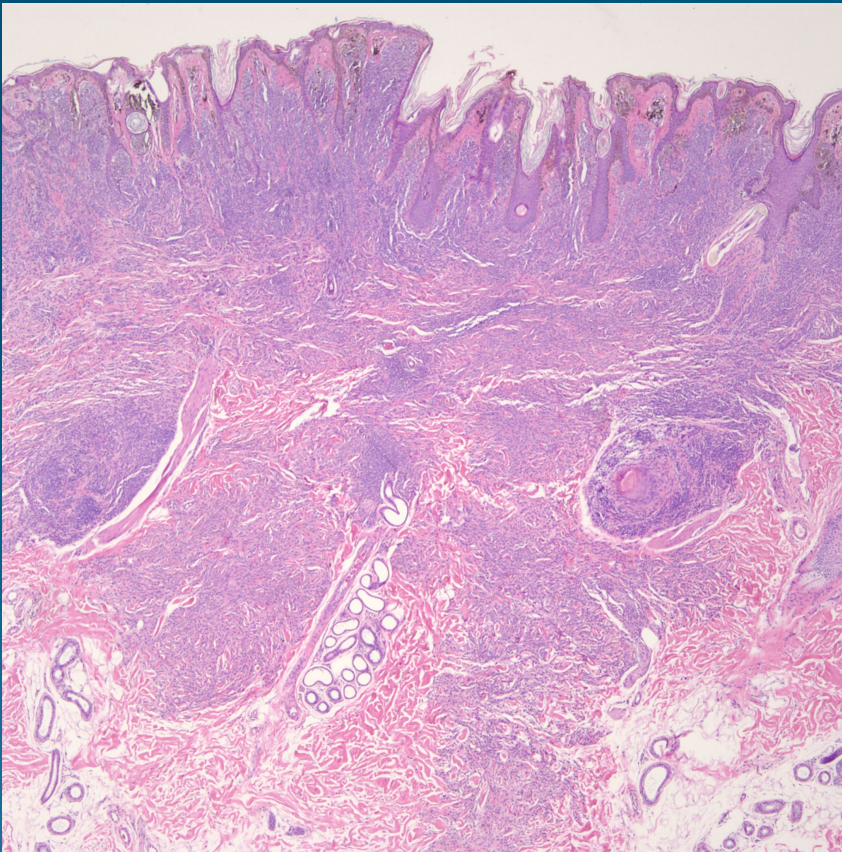

- Asymmetric melanocytic proliferation with splaying of collagen fibers and infiltration into pilosebaceous units and eccrine ducts
- Melanocytic maturation with descent and no cytologic atypia in deep dermal melanocytes