What is the best diagnosis?

- A. Neutrophilic eccrine hidradenitis
- B. Sclerosing sialadenitis
- C. Hidradenitis suppurativa
- D. Acanthosis nigricans
- E. Fox-Fordyce disease

Hidradenitis suppurativa

Pearls



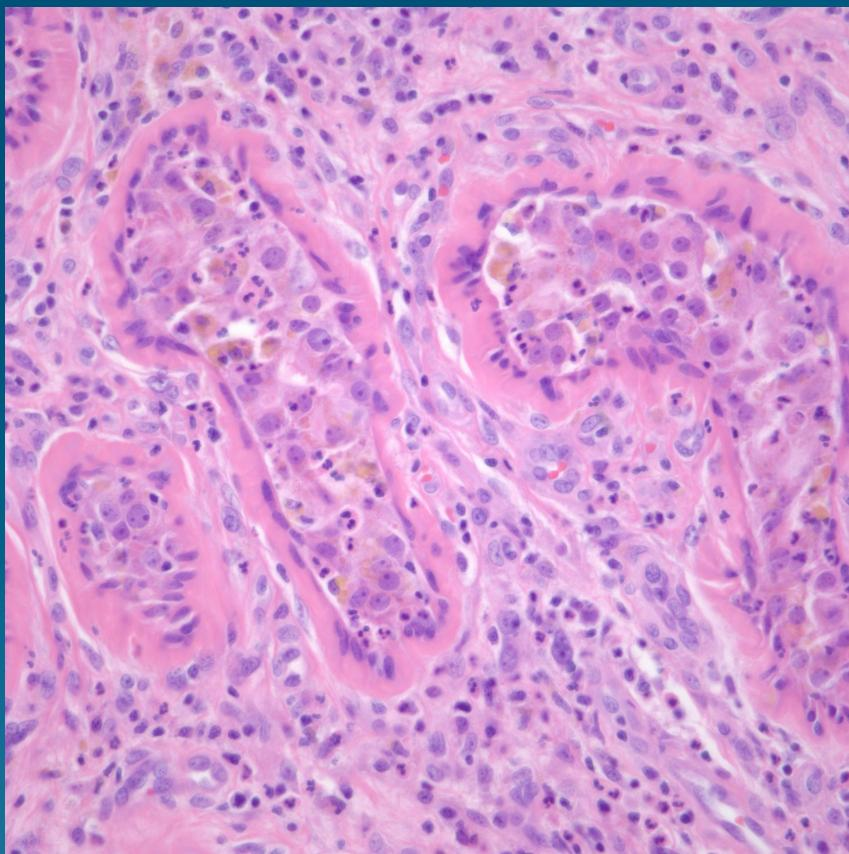

- Deep dermal abscess may be surrounded by granulation tissue and scar
- Variable degree of intraepidermal apocrine abscesses