# What is the best diagnosis?

- A. Solar Lentigo
- B. Lentiginous junctional nevus
- C. Melanoma in situ, lentigo maligna type
- D. Pigmented actinic keratosis
- E. Superficial basal cell carcinoma, pigmented type

# Solar Lentigo

# Pearls



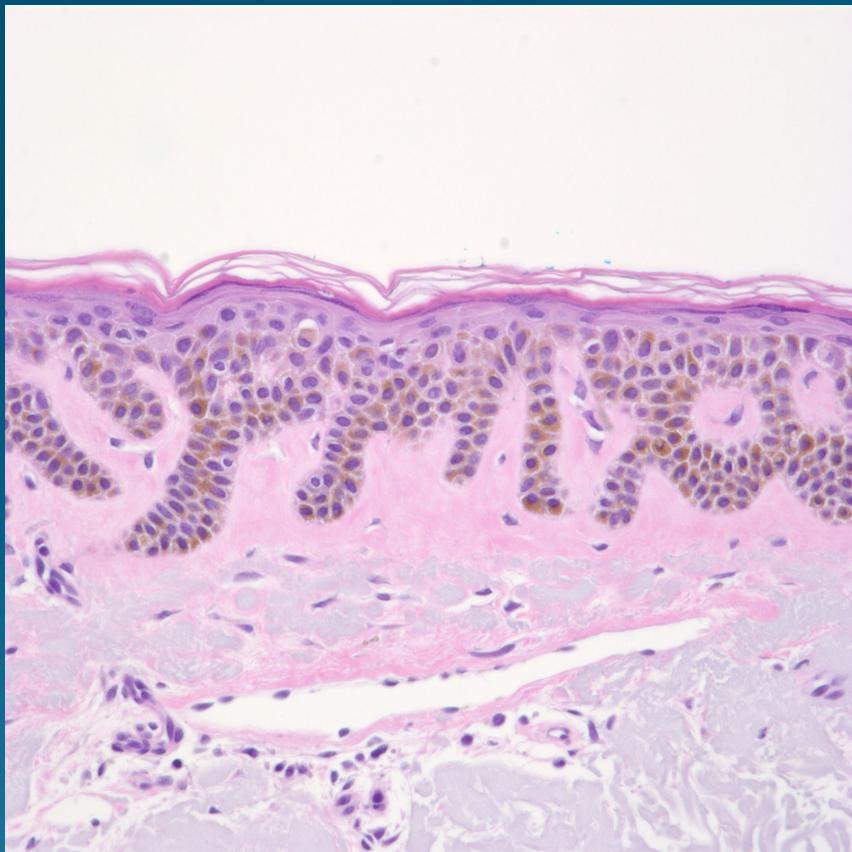

- Delicate projections of rete ridges with even melanin pigmentation
- Resembles “puppy feet”
- No cytologic atypia of keratinocytes or melanocytes
- If hyperplasia of melanocytes increases to nests, may merge with lentiginous junctional nevus (jentigo)