# Lupus Profundus

# Pearls



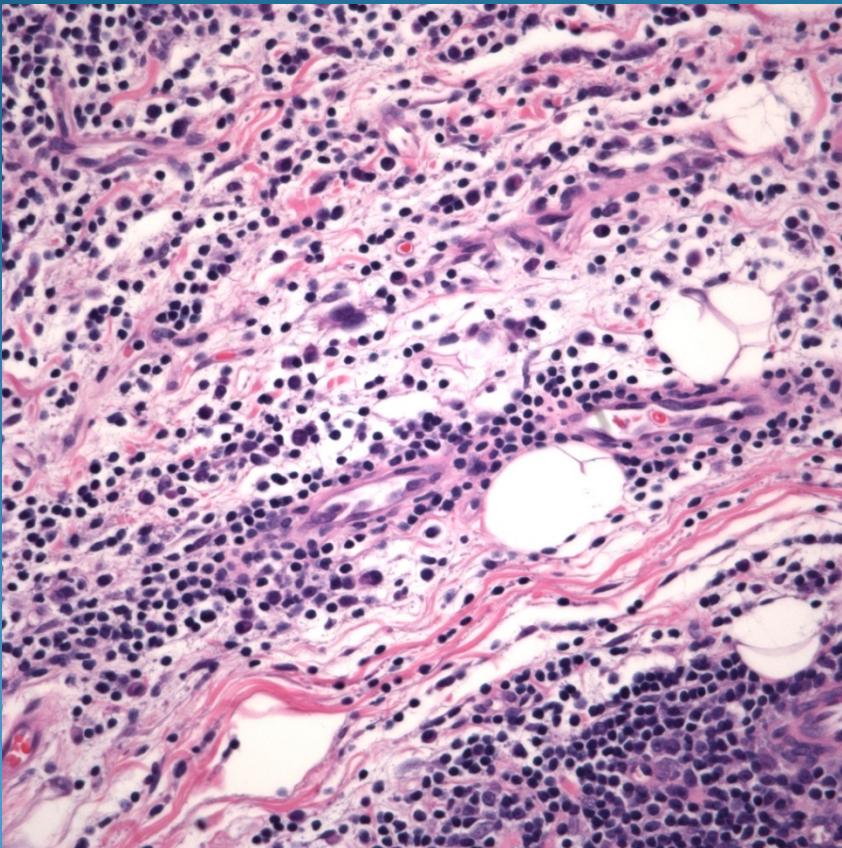

- Diffuse lobulocentric proliferation of mature lymphocytes and plasma cells
- Mucinous degeneration of fat
- No cytologic atypia of inflammatory cells
- May have overlying dermal changes of lupus
- Rule out T-cell dyscrasia/subcutaneous T-cell lymphoma